*Figure 3. Internal and External Anal Sphincter Muscles*



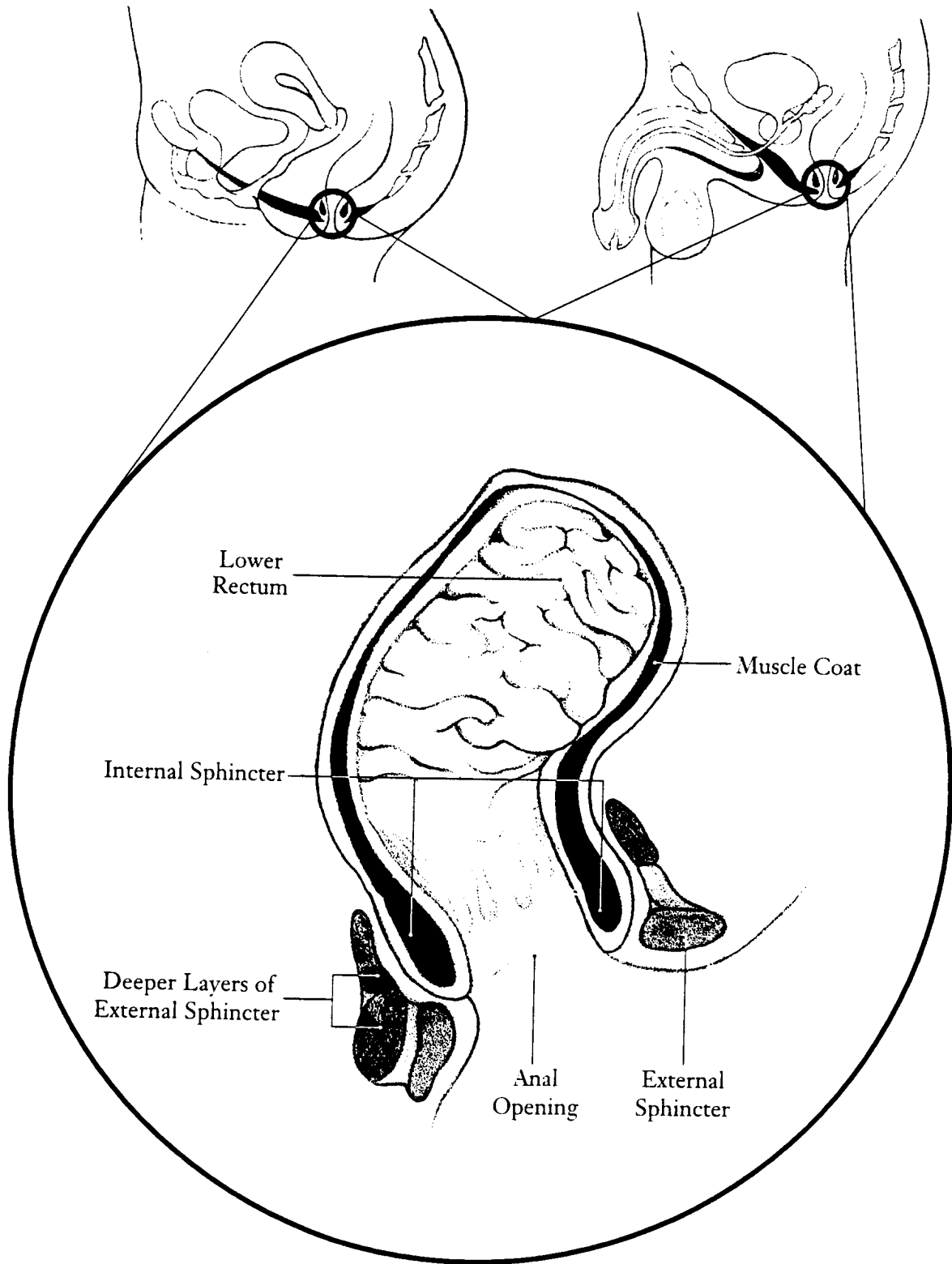

**Figure 4. Anatomy of the Rectum**



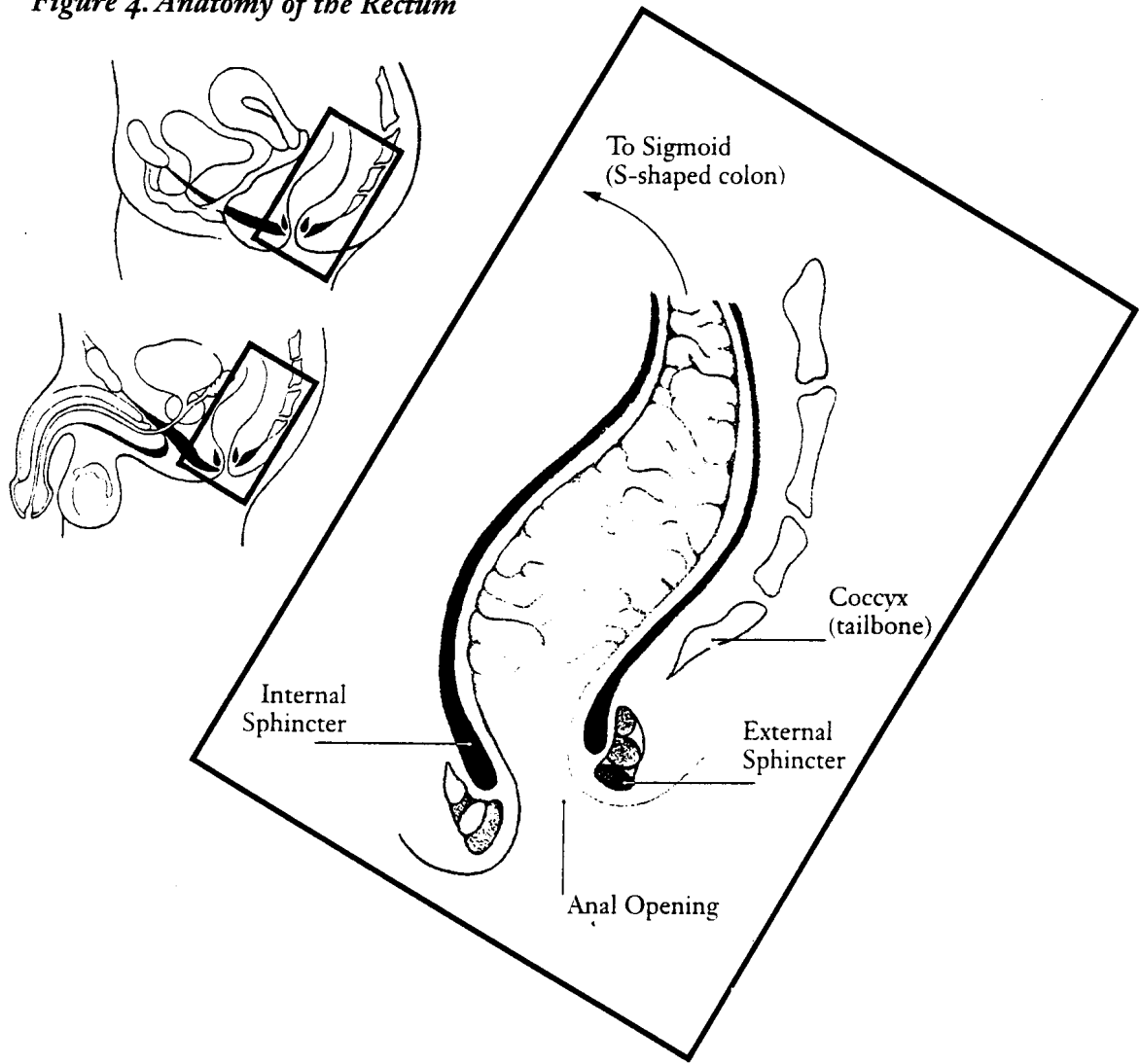

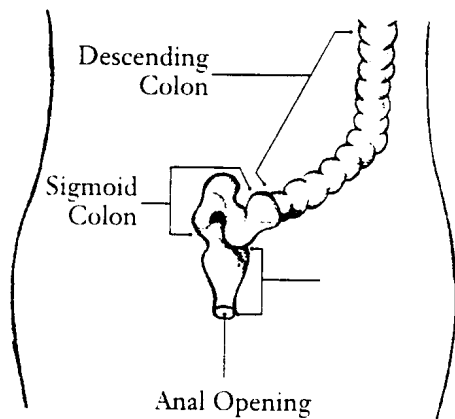

**Front View of Body**  
showing relationship between  
the rectum and the colon



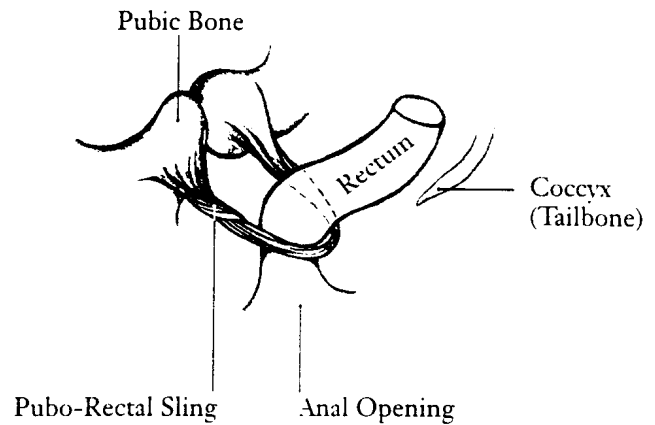

**The Pubo-Rectal Sling Muscle**  
supporting the rectum  
and causing its first curve

*Figure 5. Effects of Angle of Entry on Rectal Insertion.*

At improper angle, an object runs into the rectal wall resulting in pain or, if force is used, possible tissue damage.



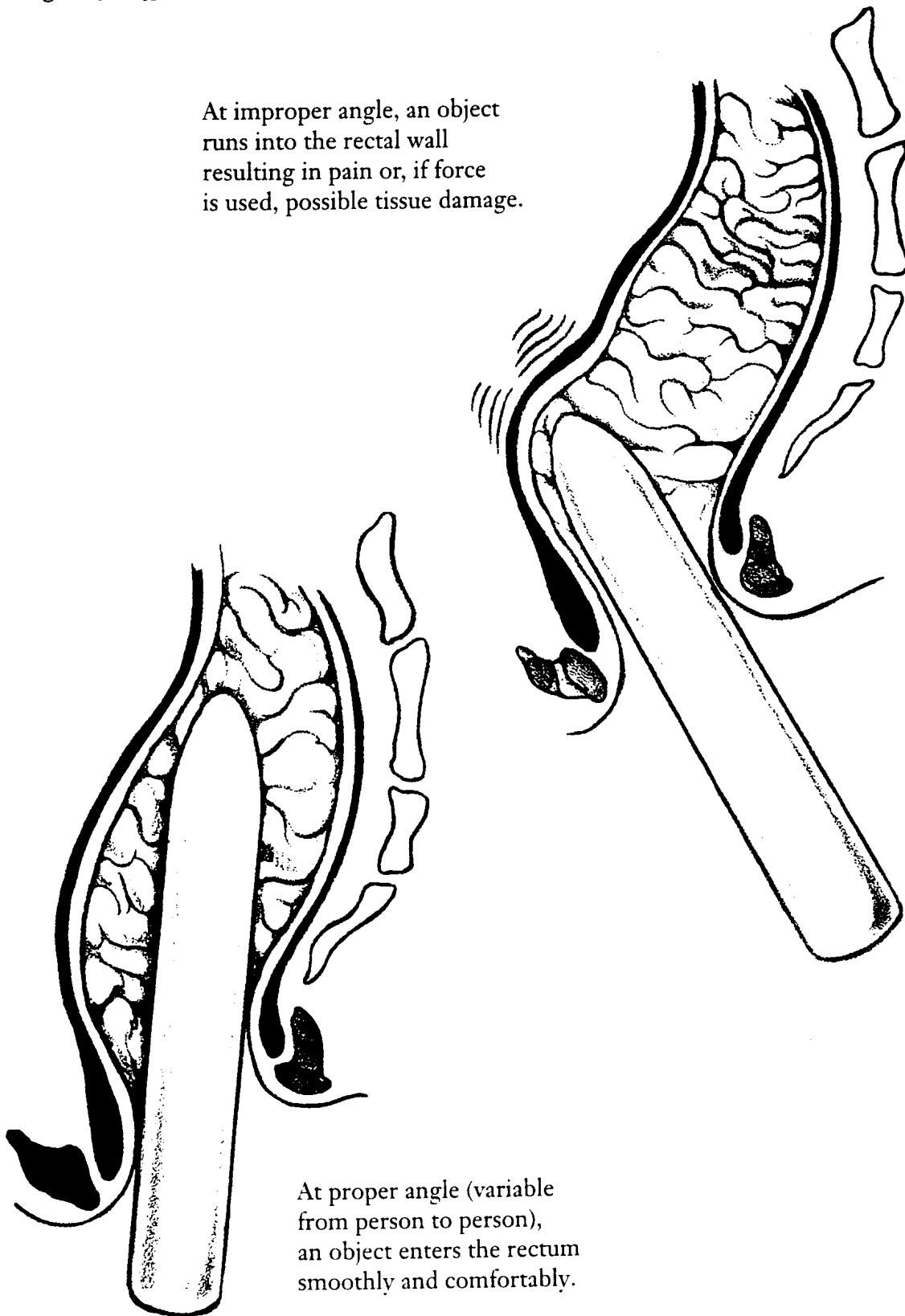

At proper angle (variable from person to person), an object enters the rectum smoothly and comfortably.